Pancreatitis Caused by Campylobacter Enteritis

C consultant360.com/article/infectious-diseases/infectious-diseases/pancreatitis-caused-campylobacter-enteritis

Authors:

Vaibhav Rastogi, MD

Department of Graduate Medical Education, North Florida Regional Medical Center, Gainesville, Florida; Department of Medicine, University of Central Florida College of Medicine, Orlando, Florida

Shreyans Mayur Doshi, MD

Department of Graduate Medical Education, North Florida Regional Medical Center, Gainesville, Florida; Department of Medicine, University of Central Florida College of Medicine, Orlando, Florida

Mehak Gandhi, MD

Department of Graduate Medical Education, North Florida Regional Medical Center, Gainesville, Florida; Department of Medicine, University of Central Florida College of Medicine, Orlando, Florida

Devina Singh, MD

Department of Graduate Medical Education, North Florida Regional Medical Center, Gainesville, Florida; Department of Medicine, University of Central Florida College of Medicine, Orlando, Florida

Jerry Sayre, MD

Department of Graduate Medical Education, North Florida Regional Medical Center, Gainesville, Florida; Department of Medicine, University of Central Florida College of Medicine, Orlando, Florida

Pulkit Arora, MD

Department of Graduate Medical Education, North Florida Regional Medical Center, Gainesville, Florida

Citation:

Rastogi V, Doshi SM, Gandhi M, Singh D, Sayre J, Arora P. Pancreatitis caused by *Campylobacter* enteritis [published online September 24, 2018]. Infectious Diseases Consultant.

A 30-year-old man presented to the emergency department with upper abdominal pain radiating to the back.

History and physical examination. The onset of pain was approximately 4 to 5 days prior, and he rated it as 8 of 10 in intensity. The pain was associated with diarrhea, including 1 episode of hematochezia. He denied nausea, vomiting, or any other symptoms. He denied any medical conditions or past surgical procedures. His social history was positive for occasional alcohol consumption (1-2 beers), but he denied tobacco or drug use. Epigastric tenderness was present on physical examination. His vital signs were stable at presentation, with normal temperature.

Diagnostic tests. Laboratory findings were pertinent for mildly elevated lipase (682 U/L), mild hypertriglyceridemia (170 mg/dL), and normal calcium. Abdomen ultrasonography showed no signs of cholecystitis or cholelithiasis. Computed tomography (CT) scan of abdomen showed duodenal inflammation (**Figure 1**).

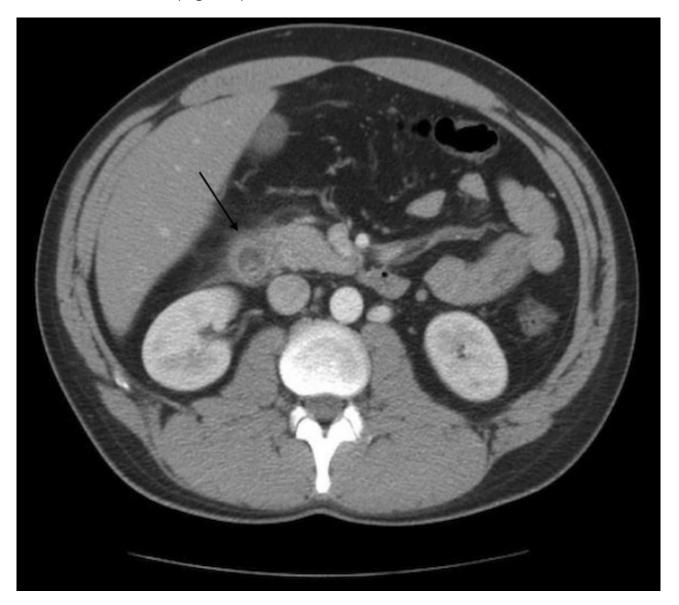

Figure 1. CT scan of the abdomen on day 0 showing an inflamed duodenum (arrow).

The patient's symptoms worsened over the course of admission. The lipase level continued to rise and reached 5156 U/L on day 2 of admission. Findings of a follow-up CT scan of the abdomen (**Figure 2**) and magnetic resonance cholangiopancreatography (MRCP) (**Figure 3**) were consistent with severe pancreatitis.

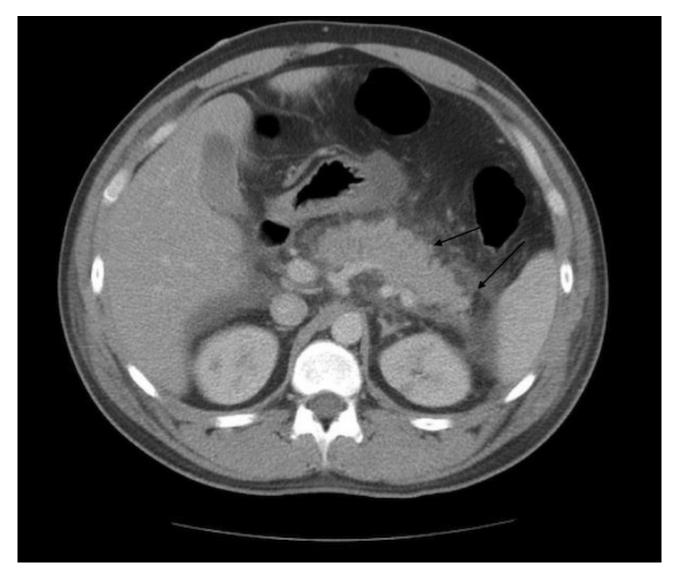

Figure 2. CT scan of the abdomen on day 3 showing moderate to severe peripancreatic inflammatory changes, mainly affecting body and tail of pancreas (arrows).

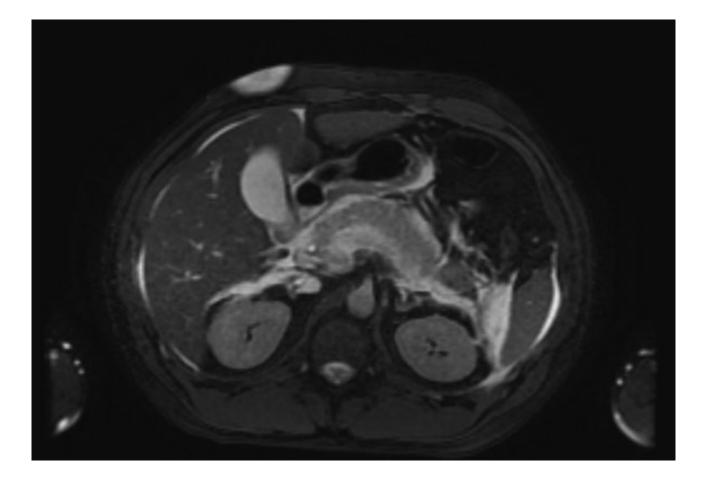

Figure 3. MRCP showing increased peripancreatic fluid consistent with progressed severe pancreatitis. No choledocholithiasis, biliary stricture, or biliary duct dilation were noted.

The etiology of the pancreatitis was unclear. Tests to evaluate for infectious and autoimmune causes were ordered. Serology test results were negative for viral infections including hepatitis, cytomegalovirus, and Epstein-Barr virus. Results of an autoimmune antibody panel were negative. Immunologic study results showed low levels of immunoglobulin G (548 mg/dL), immunoglobulin G1 (321 mg/dL) and immunoglobulin G3 (19 mg/dL). The levels of immunoglobulin G2 and G4 were normal. Stool studies were positive for *Campylobacter jejuni* antigen.

Treatment and outcome. The patient was treated conservatively with intravenous fluids and analgesia for pancreatitis and *C jejuni* diarrhea. Gradual improvement was noted in diarrhea and abdominal pain. Lipase levels trended downward. The diarrhea eventually subsided; thereafter, the patient was discharged home with outpatient follow-up with a gastroenterologist.

NEXT: Discussion >>

Discussion. Acute pancreatitis is one of the most prevalent etiologies of acute abdomen with a progressively rising incidence rate. Hospital admission rates attributed to pancreatitis have risen by 20% in the past 10 years.¹ The most common etiologies include gallstones (approximately 40%) and alcohol use (approximately 30%). Other cases of acute pancreatitis are idiopathic or related to hypertriglyceridemia, drug use, trauma, and endoscopic retrograde cholangiopancreatography.¹

Infections rarely precipitate pancreatitis. Viruses such as mumps virus, coxsackievirus, hepatitis B virus, cytomegalovirus, varicella-zoster virus, herpes simplex virus, and HIV have been reported to cause pancreatitis.² Bacteria associated with pancreatitis include Mycoplasma, Legionella, *Salmonella enterica* subsp *enterica* ser Typhi, *Leptospira*, *Campylobacter*, *Yersinia enterocolitica*, and *Yersinia pseudotuberculosis*.^{2,3} Certain fungi and parasites also have been linked to pancreatitis.²

Infection with *Campylobacter*, a gram-negative bacteria, is one of the most common etiologies for diarrheal illness in the United States. *C jejuni* and *Campylobacter coli* are mainly responsible for diseases in humans. The transmission usually occurs through contaminated food (especially meat) and water.⁴ It is well known for causing bloody or watery diarrhea. However, extraintestinal manifestations or disorders such as endocarditis, glomerulonephritis, meningitis, and pancreatitis can also be seen as a consequence of *Campylobacter* infection.⁵

The exact pathogenesis of *Campylobacter*-induced pancreatitis is unknown. Multiple theories have been postulated for the bacterial causation of pancreatitis. These include translocation of the bacteria from the gut to the pancreas or direct spread from any other surrounding organ.³ They can also spread through the blood vessels and lymphatics or can directly intrude the bile duct or pancreatic duct.² Autoimmune-mediated pancreatitis as a result of host immune response to the offending pathogen might also be a cause.³

Prior studies have shown the association of pancreatitis with *Campylobacter* infection.^{3,5,6} Pitkänen and colleagues⁵ retrospectively analyzed data from 188 hospitalized patients with *Campylobacter* enteritis. They found that 11 patients had pancreatitis. The age of occurrence varies widely, and there is no gender-based difference. The development of pancreatitis is seen 3 to 7 days after the enteritis presentation.³

A true causal relationship between *Campylobacter* enteritis and pancreatitis has not yet been established. *Campylobacter* is considered the causative entity if other factors causing

pancreatitis have been ruled out and concomitant *Campylobacter* infection is present. In our patient's case, we ruled out other factors (occasional alcohol intake, no smoking, no gallstones, mild hypertriglyceridemia, normal autoantibody titers, normal or low immunoglobulin G levels, normal serum calcium, no trauma, no home medications, and no anatomic abnormalities in the pancreas) to diagnose *Campylobacter* enteritis as the source of pancreatitis.

Campylobacter enteritis is commonly a self-limited infection.⁴ The management of pancreatitis in such cases depends on the underlying gastroenteritis and usually is supportive therapy, including intravenous fluids, electrolyte management, and bowel rest.³ Antibiotics can be used if the patient is not improving with supportive therapy or if severe disease develops. In our patient, piperacillin-tazobactam was started for pneumonia, which might have also covered *Campylobacter* infection.

References:

- 1. Forsmark CE, Vege SS, Wilcox CM. Acute Pancreatitis. *N Engl J Med*. 2016;375(20):1972-1981.
- Parenti DM, Steinberg W, Kang P. Infectious causes of acute pancreatitis. *Pancreas*. 1996;13(4):356-371.
- 3. Kobayashi R, Matsumoto S, Yoshida Y. Case of acute pancreatitis associated with *Campylobacter* enteritis. *World J Gastroenterol*. 2014;20(23):7514-7517.
- 4. Dasti JI, Tareen AM, Lugert R, Zautner AE, Gross U. *Campylobacter jejuni*: a brief overview on pathogenicity-associated factors and disease-mediating mechanisms. *Int J Med Microbiol*. 2010;300(4):205-211.
- 5. Pitkänen T, Pönkä A, Pettersson T, Kosunen TU. *Campylobacter* enteritis in 188 hospitalized patients. *Arch Intern Med.* 1983;143(2):215-219.
- 6. Ezpeleta C, de Ursua PR, Obregon F, Goñi F, Cisterna R. Acute pancreatitis associated with *Campylobacter jejuni* bacteremia. *Clin Infect Dis*. 1992;15(6):1050.